Contrast Agents In computed tomography: A Review

A.Steffina Lydia Jascinth¹, CH.Uma Reddy², G.Sathees Chandra Mouli³, R.Sudharshan⁴, A.Feroz Khan⁵, M.Anitha⁶

^{1,3,5,6} postgraduate student Department of Oral Medicine and Radiology, Ultra's Best Dental Science College, Madurai
 ²Professor and Head of the Department of Oral Medicine and Radiology, Ultra's Best Dental Science College, Madurai
 ⁴Reader Department of Oral Medicine and Radiology, Ultra's Best Dental Science College, Madurai

ARTICLEINFO



Keywords: contrast agent,computed tomography,factors,anaphylaxis

ABSTRACT

CT is a non-invasive diagnostic tool that allows for three dimensional visual reconstruction and slices of tissues of interest. CT imaging today is less time consuming, less expensive, and more readily available when it is compared with MRI and positron emission tomography (PET) .The identification of a disease may be difficult due to very low contrast between pathological tissues for example tumors and metastases , organ structures and tissues around the site of interest.Contrast agents are boon in dentistry since it increases the density of tissues of desired area and thus blocks x-ray transmission thereby helps in better visualization of the structures.The choice of contrast agent depends on routes of administration, desired region of interest , suspected diagnosis and it should be non toxic to the tissues.This article is a review on contrast agents ,their adverse effects and management.

Introduction

Contrast Enhanced Computed tomography studies of various body parts achieve increased attenuation in tissue of interest without intervention from surrounding structures. Multi detector contrast enhanced computed tomography replaces several conventional diagnostic imaging methods with faster examination. excellent contrast enhancement. multiplanar perfusion measurement and capabilities.contrast agents improves the visibility of internal bodily structures in imaging techniques such as computed tomography (CT), When an agent enhances visibility of a particular area, it is called "contrast enhancing".1 When tissues of interest are less than 50 HU Contrast agents results in greater differences in CT attenuation and thereby improves the quality of the images . Hence, contrast imaging agents are often used and required for better visibility of the tissue of interest by X-ray CT.¹

Ideal Requirements of contrast agents:

- The contrast agent must improve the visualization of the area of interest by increasing the absolute CT attenuation difference between the target tissue and surrounding tissue and fluids;
- The imaging media should contain a high mol% of the X-ray attenuating atom per agent thereby reducing the volume and concentrations of contrast media needed for imaging;

^{*} Corresponding author: Dr.A.Steffina Lydia Jascinth, postgraduate student Oral Medicine and Radiology, Ultra's Best Dental Science College, Madurai-Chennai Highway, Madurai - 625104Phone no: +919585852217Email ID: steffinalydia@gmail.com

- The retention-time of the contrast agent in the tissues should be sufficiently long for completion of a CT scan ;
- The contrast agent must localize the tissue of interest and possess favorable biodistribution and pharmacokinetic profiles;
- The contrast agent should be readily soluble or form stable suspensions at aqueous physiological conditions with low viscosity;
- The contrast agent and its metabolites should be non-toxic; and
- The contrast agent should be cleared from the body in a reasonably short amount of time, usually within 24hrs.¹

Types of contrast agents

Iodine(Z=53) was first introduced as the atom of choice in imaging applications of computed tomography. First water-soluble imaging agents which were introduced are sodium and lithium iodide. Small-molecule iodinated contrast agents can be separated as "ionic," and the "non-ionic" molecules. Ionic compounds interact with greater tendency to biological structures Due to high osmolality of ionic contrast agents renal toxicity , vasodilatation, bradycardia, pulmonary hypertension occurs. Pain at the site of injection is more common with ionic contrast media. Highosmolality contrast media results in lower radiodensity due to osmotic dilution.²

To overcome the problems associated with highosmolality, non-ionic iodinated contrast media are used.These non-ionic contrast agents possess lower osmolality and lower adverse effects. All currently used ICM are chemical modifications of a 2,4,6-triiodinated benzene ring.contrast agents are water soluble due to hydroxyl and amide groups. Ionic contrast media are classified on the basis of their physical ,chemical characteristics, chemical structure, osmolality, iodine content, and ionization in solution. Routinely in practise categorization based on osmolality is widely used.²

High osmolality contrast media

Chemical structure of high osmolality contrast media consist of a tri-iodinated benzene ring with 2 organic side chains and a carboxyl group. The ionization at the carboxyl-cation bond makes the agent water soluble.³The osmolality in solution ranges from 600 to 2100 mOsm/kg, versus 290 mOsm/kg for human plasma. Adverse reactions of contrast media are usually based on osmolality.³

Low osmolality contrast media:

There are 3 types of low-osmolality ICM:

(1) nonionic monomers, (2) ionic dimers, and (3) nonionic dimers.

Nonionic monomers

The structure of non ionic momomers consist of triiodinated benzene ring ,hydrophilic hydroxyl group .Because of the presence of hydrophilic group ,it is made water soluble. Nonionic monomers do not ionize in solution due to lack of carboxyl group. Thus, for every 3 iodine atoms, only 1 particle is present in solution . Therefore, at a given iodine concentration, nonionic monomers have approximately one half the osmolality of ionic monomers in solution. At normally used concentrations, 25-76%, nonionic monomers have 290-860 mOsm/kg.³

Nonionic monomers are subclassified according to the number of milligrams of iodine in 1 mL of solution .

Name T	ype	Iodine content	mOsm/kg	Osmolalitytype
Ionic				
Diatriazoate(Hypaque 50)	Monomer	300	1550	HOCM
Metrizoate Isopaque(conray	370	2100	HOCM	
Ioxaglate(Hexabrix)	Dimer	320	580	LOCM
Non Ionic				
Iopamidol(Isovue-370)	Monomer	370	796	LOCM
Iohexol(omnipaque 350)	Monomer	350	884	LOCM
Iodixanol(visipaque 320)	Dimer	320	290	IOCM

Table 1:commonly used contrast media⁴

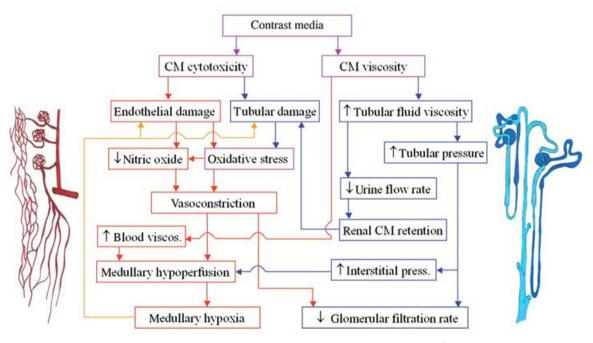

Fig:1 Pathogenesis of contrast media induced nephropathy7

Common nonionic monomers are iohexol, iopamidol, ioversol, and iopromide.³

The nonionic monomers are the contrast agents of choice. In addition to their non ionic nature and lower osmolalities, they are potentially less chemotoxic than the ionic monomers.³

Ionic dimmers

The Ionic dimers are formed by joining 2 ionic monomers and eliminating 1 carboxyl group. It contain 6 iodine atoms for every 2 particles in solution. The only commercially available ionic dimer is ioxaglate . Ioxaglate has a concentration of 59%, or 320 mg I/mL, and an osmolality of 600 mOsm/kg. Due to high viscosity ioxaglate it is not manufactured in higher concentrations . Ioxaglate is used primarily for peripheral arteriography.³

Non ionic dimers

Nonionic dimers are formed by joining two nonionic monomers. For every 1 particle there will be six iodine atoms in solution. The nonionic dimers have the lowest osmolality of all the contrast agents. At approximately 60% concentration by weight, these agents are iso-osmolar with plasma. Because of high viscosity they have limited clinical usefulness. Examples of nonionic dimers are iotrol and iodixanol.³

Route of administration: various studies on contrast media shows studies that intravenous contrast media has lesser side effects than intra-arterial contrast media

. Radiographic contrast media are more nephrotoxic when given intra-arterially due to higher acute intrarenal concentration , particularly if the arterial injection is suprarenal. It has been shown that, while performing aortography, the closer the renal arteries

Journal Of Applied Dental and Medical Sciences 2(2);2016

when injecting contrast medium , the higher the risk of CIN is.²

Factors Affecting Contrast Enhancement and Scan Timing

Contrast enhancement at CT is affected by numerous interacting factors. These factors may be divided into three categories: patient, contrast medium, and CT scanning.

Since Iodine dose is commonly adjusted for body size on the basis of the 1:1 linear proportionality, it results in overestimation of the required iodine dose in obese patients. Iodine dose adjustment in obese patients should based on lean body weight or body surface.⁵

Cardiac Output and Cardiovascular Circulation

The most important patient-related factor affecting the timing of contrast enhancement is cardiac output and cardiovascular circulation.

Women has lesser blood volume compared to males for a given body weight and height and this explains the clinical observation of higher contrast enhancement in female patients than male patients with the administration of a fixed iodine load per body weight⁵

Venous Access Site

The arrival rate and Peak enhancement of contrast medium depends on the intravenous access sites. The preferred venous site is antecubital vein for intravenous contrast medium administration.

A fast injection is necessary for fast scan but requires more accurate scan timing. Faster injection rates with a fixed volume of contrast medium, the peaks of enhancement increase in magnitude earlier, but the duration of high magnitude enhancement decreases.⁵

Reaction	Etiology	Monitor	Т	Freatment				xygen		legs 60_; oxygen, 6–10 L/min;
Anaphylactoid						and		turation,	rapid	
utricaria	Anaphylactoid	Initial size wth marking and follow	50 mg orally/in epineph	7 none; <u>diphenhydramine</u> , 25– ntramuscularly/intravenously; hrine (1:1,000), 0.1–0.3 <u>mL</u> aneously/intramuscularly		tachycardia (fast pulse)	p	ılse, BP	intraven (1:10,00 1 mL ir emergen medical	0), ntravenously (slowly); call the ncy
Bronchospasm	Anaphylactoid reaction	Oxygen saturation, pulse, BP	metapr 2–3 put epineph	airway; oxygen, 6–10 L/min; <u>oterenol/terbutaline</u> inhaler, ffs; hrine (1:1,000), 0.1–0.3 <u>mL</u> aneously/intramuscularly;		Nonanaphylactoi Cardiac arrhythmia	d Ionic abnormalities; chemical variations	Oxyg satur: pulse, ECG	ation,	Follow ACLS* protocols; call the emergency medical team
					-	Hypertension	Histamine release of	Oxyg satur:		Nitroglycerine, 0.4 mg sublingually;
Facial or Anaphylactoid Oxygen laryngeal reaction saturation edema pulse, BP	-	(slowly) if hypotensive; call the emo medical team Secure airway; oxygen, 6–10	avenously mergency 10 L/min;		catecholamine	e puls ECC	·	 nitroglycerine; 2% ointment; phentolamine, mg intravenously for pheochromocytoma; call the emergency medical team 		
	pulse,	e, BP	epinephrine (1:1000), 0.1–0.3 <u>mL</u> subcutar intramuscularly; epin (1:10,000),	Seizures meously/ inephrine owly) if	Seizures	Ionic abnormalities; <u>chemOsmolar</u> changes, causing large fluid volun shiftsical variations	Oxyg satur: pulse, ECG	tion,	Secure airway; oxygen, 6–10 L/min; diazepam, 5 mg intramuscularly/intravenously; midazolam, 0.5–1 mg intravenously; phenytoin infusion, 15–18 mg/kg at 50 mg/min; call the emergency medical team	
						Pulmonary <u>edema</u>	<u>Osmolar</u> changes, causing large fluid volun shifts	Oxygı satur: ae pulse, ECG	tion,	Secure airway; oxygen, 6–10 L/min; <u>furosemide</u> , 20–40 mg intravenously (slowly); morphine, 1–3 mg intravenously; call the emergency medical team

Table 2:Management of contrast media reactions⁸

Injection duration

Contrast Medium Concentration

 To avoid injection at higher rate contrast medium is administered in high iodine concentration
 A potential disadvantage of contrast medium with high concentration is high viscosity.⁵ Dose is considered a risk factor for adverse contrast reactions and nephropathy.The maximum recommended adult dose of iohexol (omnipaque;is of 250mL of omnipaque 350 or 291mL of omnipaque 300.⁶

Contrast reactions

There are 2 basic types of contrast reactions; the first is the anaphylactoid reaction, and the second is the nonanaphylactoid reaction

Since Metformin is mainly eliminated via the kidneys (90%) it is advised in diabetic patients that metformin should be held 24-48 h before CM exposure to avoid the risk of lactic acidosis and restarted when clinically appropriate (e.g. no development of CIN or when renal function returns to baseline).⁹

Conclusion

Iodinated CM stays as the sole agent for diagnostic and interventional vascular procedures.To prevent contrast media reactions always use minimal volume of contrast media and avoid administration of nephrotoxic medications with contrast agents as possible.¹⁰

References

- Hrvoje Lusic and Mark W. Grinstaf .X-Ray computed Tomography Contrast Agents Chem. Rev., 2013, 113 (3), pp 1641–1666
- Jeffrey J. Pasternak and Eric E williamson Clinical Pharmacology, Uses, and Adverse Reactions of Iodinated Contrast Agents: A Primer for the NonradiologistMayo Clin Proc. 2012 Apr; 87(4): 390– 402.
- 3. http://emedicine.medscape.com/article/422855overview
- Kyongtae T. Bae.Intravenous Contrast Medium Administration and Scan Timing at CT: Considerations and Approachese July 2010Volume 256, Issue 1
- Dean PB, Violante MR, Mahoney JA. Hepatic CT contrast enhancement: effect of dose, duration of infusion, and time elapsed following infusion. Invest Radiol 1980;15(2):158–161.
- Lasser EC, Lyon SG, Berry cc. Reports on contrast media reactions: analysis of data from reports to the U.S. Food and Drug Administration Radiology 1997,203:605-610
- 7.Table 1: Michele Andreucci, Richard Solomon, and Adis Tasanarong, "Side Effects of Radiographic Contrast Media: Pathogenesis, Risk Factors, and Prevention," BioMed Research International, vol. 2014, Article ID 741018, 20 pages, 2014. doi:10.1155/2014/741018

8.Fig

1:Erdmann Seeliger, Mauricio Sendeski, Charanjit ,S. Rihal, Pontus B. Persson Contrast-induced kidney injury: mechanisms, risk factors, and prevention.European heart journal 2012;33(16):2007-2015

- Table:2Jagdish Singh and Aditya Daftary Iodinated Contrast Media and Their Adverse Reactions .J Nucl Med Technol 2008; 36:69–74
- 10. Nazar M. A. Mohammed, Ahmed Mahfouz,Katafan Achkar,Ihsan M.
 Rafie, and Rachel Hajar. Contrast-induced
 Nephropathy. Heart Views. 2013 Jul-Sep; 14(3): 106–116.

Source of support: Nil Conflict of Interest: None
Online available at: www.joadms.org